LATERAL CEPHALOMETRIC ANALYSIS

Male Stage 1

(Early Deciduous Dent. 3y11m±5m)



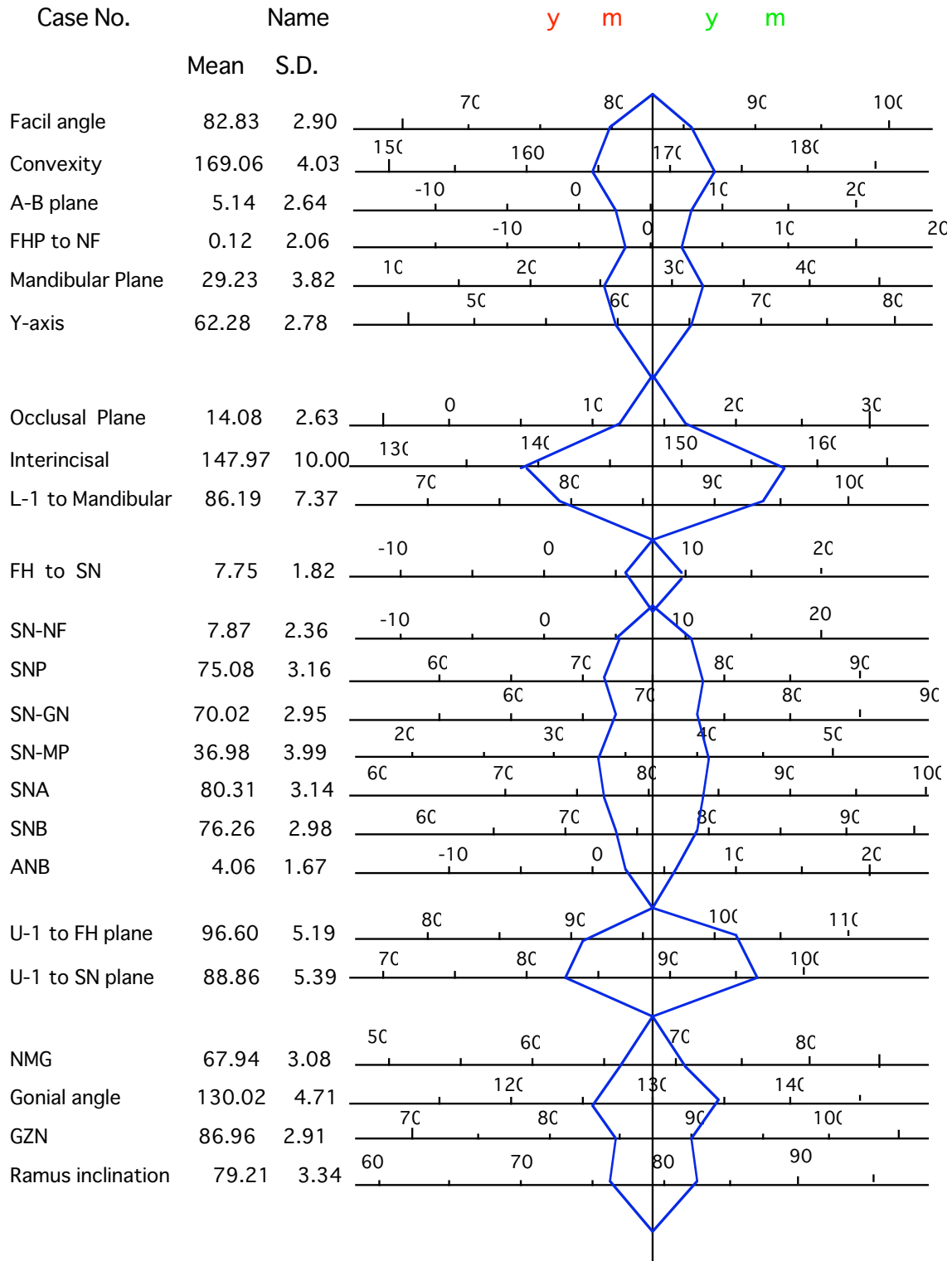

Standar by Japanese Society of Pediatric Dentistry '95