LATERAL CEPHALOMETRIC ANALYSIS

Female Stage 4

(Mid Mixed Dent. 9y1m±11m)



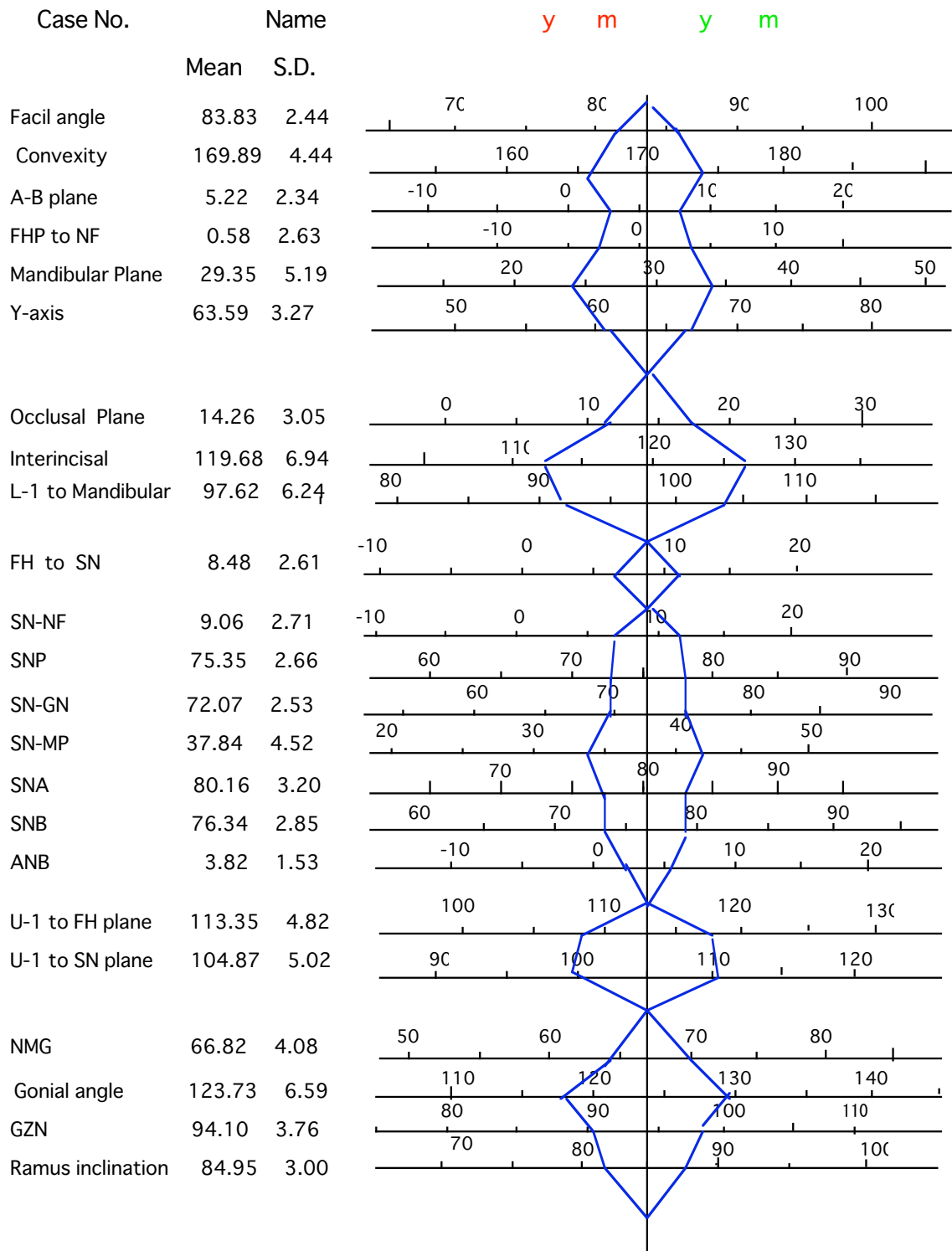

Standard by Japanese Society of Pediatric Dentistry '95